

Normal Sinus Rhythm



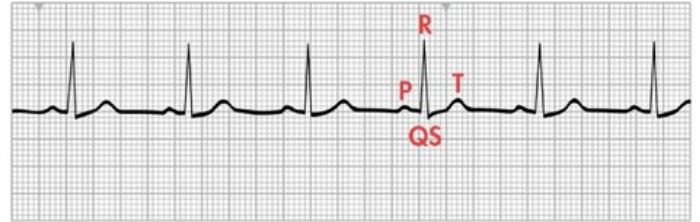

From Huszar RJ: *Basic dysrhythmias: interpretation and management*, ed 3, St. Louis, 2002, Mosby.

Copyright © 2004, 2000, Mosby, Inc. All Rights Reserved.

Sinus bradycardia



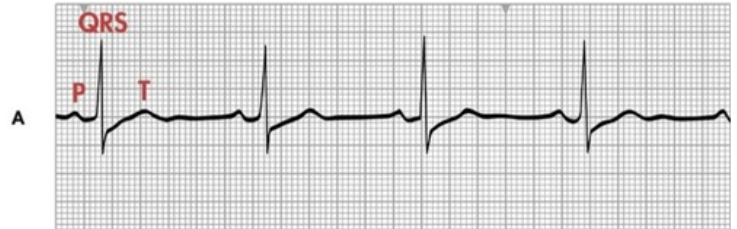

Premature atrial contraction



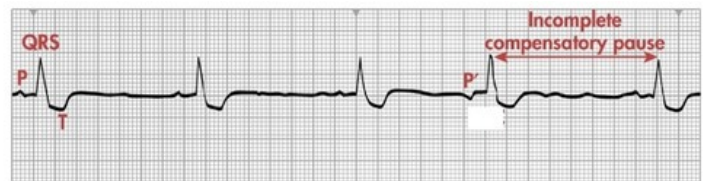

From Huszar RJ: *Basic dysrhythmias: interpretation and management*, ed 3, St. Louis, 2002, Mosby.
Copyright © 2004, 2000, Mosby, Inc. All Rights Reserved.

Paroxysmal Supraventricular Tachycardia



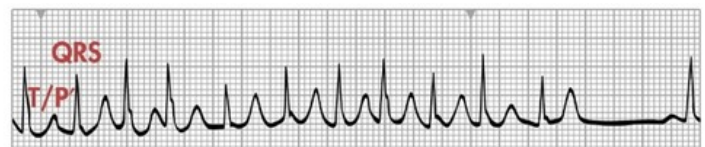

From Huszar RJ: *Basic dysrhythmias: interpretation and management*, ed 3, St. Louis, 2002, Mosby.
Copyright © 2004, 2000, Mosby, Inc. All Rights Reserved.

Atrial flutter

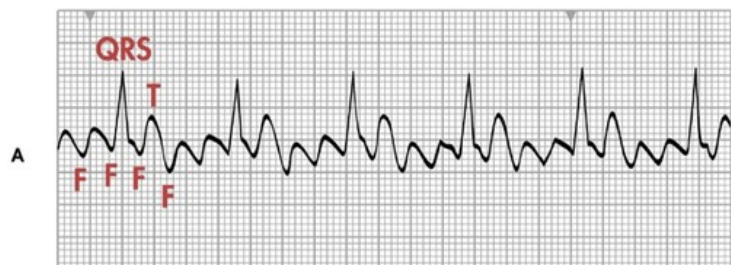

Atrial fibrillation



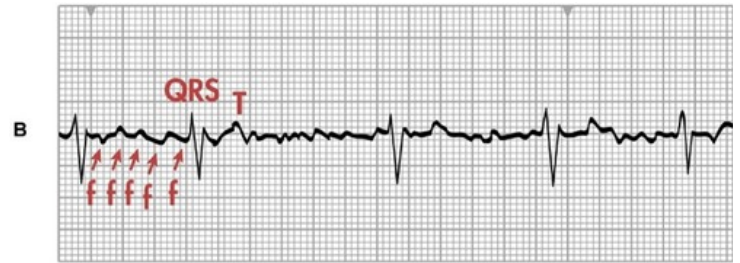

From Huszar RJ: *Basic dysrhythmias: interpretation and management*, ed 3, St. Louis, 2002, Mosby.
Copyright © 2004, 2000, Mosby, Inc. All Rights Reserved.

Junctional arrhythmia

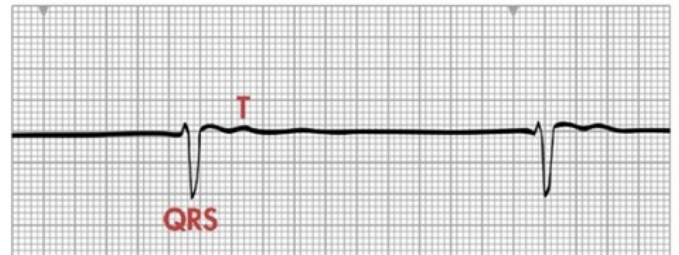

From Huszar RJ: *Basic dysrhythmias: interpretation and management*, ed 3, St. Louis, 2002, Mosby.
Copyright © 2004, 2000, Mosby, Inc. All Rights Reserved.

First-degree AV block



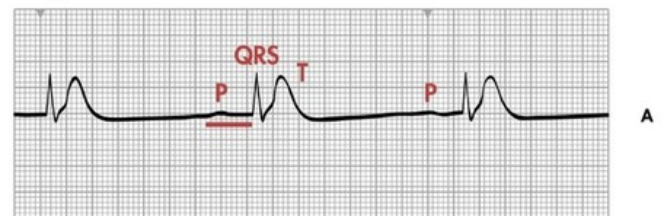

Second-Degree AV Block, Type 1-Wenckebach



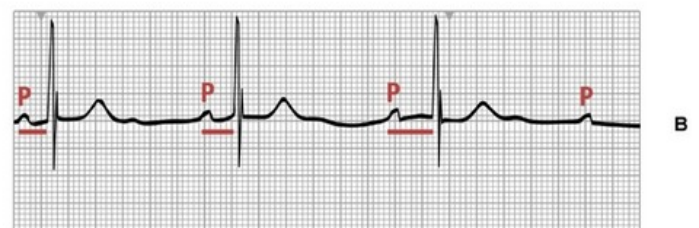

Second-Degree AV Block, Type 2



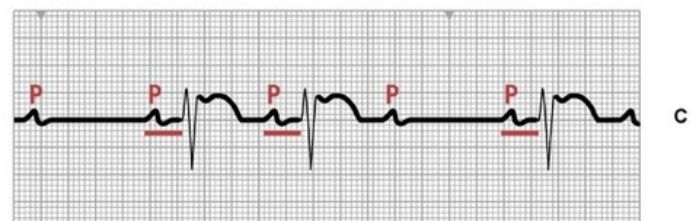

Third-Degree AV Heart Block

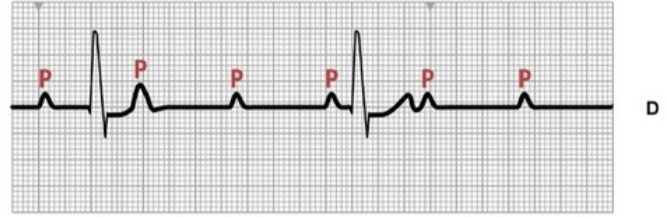

From Huszar RJ: *Basic dysrhythmias: interpretation and management*, ed 3, St. Louis, 2002, Mosby.
Copyright © 2004, 2000, Mosby, Inc. All Rights Reserved.

Premature Ventricular Contractions



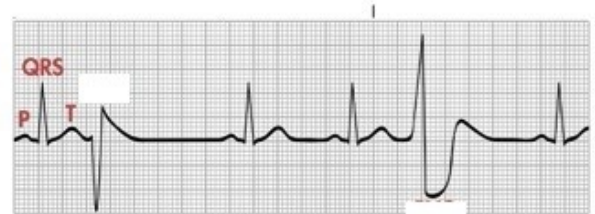

Ventricular fibrillation



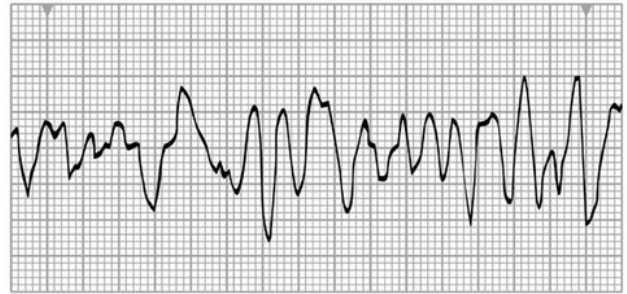

From Huszar RJ: *Basic dysrhythmias: interpretation and management*, ed 3, St. Louis, 2002, Mosby.
Copyright © 2004, 2000, Mosby, Inc. All Rights Reserved.

group beats,
couplets



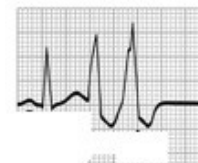

Ventricular trigeminy



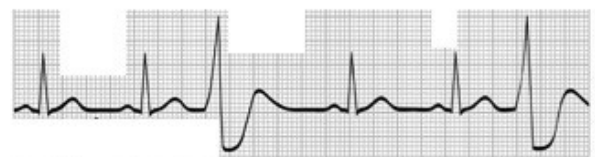

R-on-T, ventricular
bigeminy



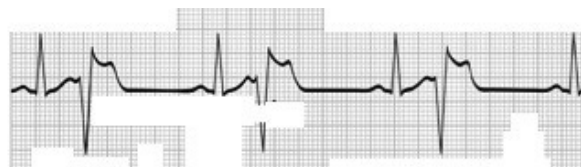

regular sinus rhythm



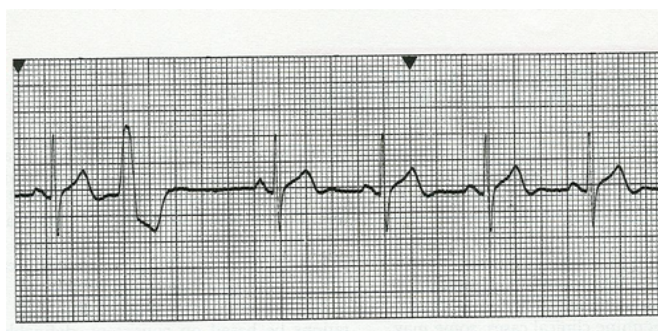

sinus bradycardia



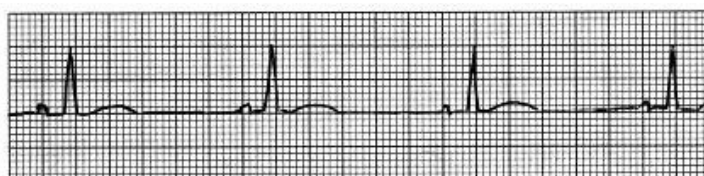

sinus tachycardia



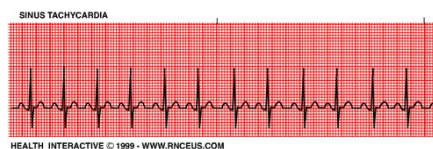

atrial fibrillation



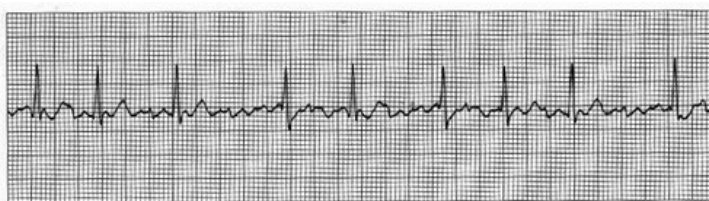

atrial flutter



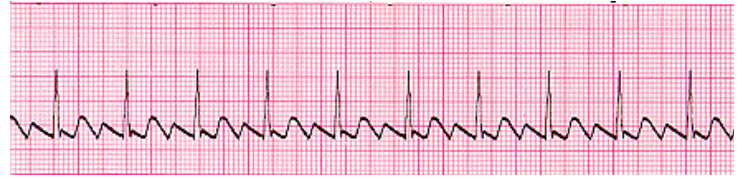

asystole



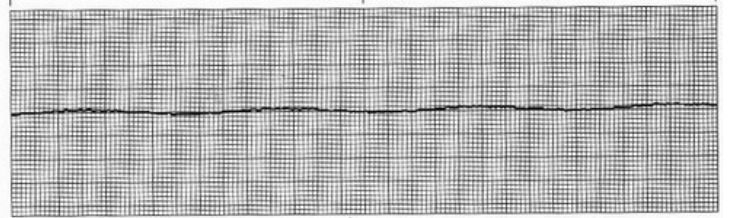

ventricular fibrillation



ventricular
tachycardia

